Nontuberculous Mycobacterial Infections

Check for updates

Faisal Jamal, MBBS, Mark M. Hammer, MD*

KEYWORDS

• Nontuberculous mycobacteria • Mycobacterium avium complex • Bronchiectasis

KEY POINTS

- Pulmonary manifestations of NTM are mostly seen in elderly population with or without underlying lung disease. MAC is the most common agent.
- The most common imaging pattern is bronchiectatic disease in elderly females without prior lung disease, with imaging findings of bronchiectasis and nodules most commonly involving the midlung zones.
- The second most commonly seen pattern is cavitary disease in elderly males with preexisting underlying lung disease, with similar radiological findings as pulmonary tuberculosis.
- Diagnostic criteria include both imaging and recurrent isolation of mycobacterium from the sputum or one isolation from bronchial wash in a symptomatic patient.

INTRODUCTION

Mycobacterial species other than Mycobacterium tuberculosis and Mycobacterium leprae constitute nontuberculous mycobacteria (NTM), also termed atypical mycobacteria. NTM infections are increasing worldwide likely due to increase in immunocompromised patients, improved diagnostic techniques, and increased life expectancy, particularly in elderly women.1-3 NTM are ubiquitous organisms commonly found in a variety of environmental sources. Pulmonary manifestations account for 80% to 90% of disease caused by NTM.^{4,5} These infections can happen in those with or without preexisting lung diseases such as chronic obstructive pulmonary disease (COPD), bronchiectasis, cystic fibrosis, pneumoconiosis, and prior tuberculosis.6,7 Depending on the scenario, patients may present acutely or with chronic manifestations, such as chronic cough. Imaging plays a key role in the diagnosis and monitoring of NTM infection.

Epidemiology and Sources of Infection

NTM are ubiquitous free-living organisms and are found abundantly in the natural environment.

They have been isolated from tap and surface water resources, soil, animals, and food and milk products.^{8,9} Humans are therefore constantly exposed to these organisms, and infection occurs mostly from aerosolized droplets from these environmental sources. Human to human transmission is rare although postulated in some cystic fibrosis lung transplant centers.^{2,10} In immunocompromised patients, like patients with HIV/AIDS, infections commonly occur through the gastrointestinal route.⁸ These organisms then gain access through lymphovascular invasion of the gastrointestinal tract leading to disseminated infection.^{6,11}

Runyon in 1959 classified mycobacteria according to their rate of growth, pigmentation in response to light, and colony morphology. They are classified as *Mycobacterium tuberculosis* complex (TB), rapidly growing NTM, and slowly growing NTM. Slowly growing mycobacteria are divided into 3 groups: photochromogens, scotochromogens, and nonchromogens based on pigmentation with light exposure.^{6,9}

Mycobacterium avium complex (MAC), also sometimes called *Mycobacterium avium intracellulare*, is the most common species causing human infections in the United States. It is followed

Department of Radiology, Brigham and Women's Hospital, 75 Francis Street, Boston, MA 02115, USA * Corresponding author.

E-mail address: mmhammer@bwh.harvard.edu

Radiol Clin N Am 60 (2022) 399–408 https://doi.org/10.1016/j.rcl.2022.01.012

0033-8389/22/© 2022 Elsevier Inc. All rights reserved.

Descargado para Eilyn Mora Corrales (emorac17@gmail.com) en National Library of Health and Social Security de ClinicalKey.es por Elsevier en mayo 24, 2022. Para uso personal exclusivamente. No se permiten otros usos sin autorización. Copyright ©2022. Elsevier Inc. Todos los derechos reservados.

Jamal & Hammer

by *Mycobacterium fortuitum* and *Mycobacterium kansasii*, and all 3 of these are slowly growing NTM. Rapid growing *Mycobacterium abscessus* is increasing in prevalence particularly due to its involvement in cystic fibrosis patients.^{2,5,12} The prevalence of NTM has been increasing worldwide and is 2 to 3 times more common than tuberculosis in the Western world.¹³ MAC is commonly seen in the United States and East Asia, and *M kansasii*, *Mycobacterium xenopi*, and *Mycobacterium malmoense* are more prevalent in Europe.¹³

MAC most commonly causes pulmonary disease, both cavitary and noncavitary forms. Hypersensitivity pneumonitis and solitary pulmonary nodules are less commonly seen. Disseminated infections occur in severely immunocompromised patients such as those with AIDS. M kansasii is the second most common respiratory isolate after MAC in the United States.¹⁴ It causes a cavitary pattern of pulmonary disease resembling tuberculosis in COPD patients and disseminated infection in immunocompromised patients such as those with AIDS. However, unlike other NTM, M kansasii is not found in soil or natural water supplies but has been frequently recovered from tap water in endemic areas. Rapidly growing M abscessus typically causes pulmonary disease in patients with bronchiectasis, similar to the bronchiectatic type typically caused by MAC. The rapid growing *M* fortuitum typically causes skin and soft tissue as well as catheter-related infections mostly by direct inoculation; and Mycobacterium chelonae causes disseminated infection in immunocompromised patients as well as rare infection in patients with esophageal dysmotility.^{12,13}

Diagnostic Criteria

Making the diagnosis of NTM is sometimes difficult because these organisms frequently colonize the airways in patients with preexisting lung disease, such as those with COPD or bronchiectasis. Moreover, cultures can also be falsely negative in infected patients, particularly in those without cavities.¹⁵ As a result, the American Thoracic Society requires clinical and radiologic criteria, in addition to microbiological results, for appropriate diagnosis (**Box 1**).

Clinical symptoms are nonspecific and include dry or productive cough, shortness of breath, fatigue, malaise, and hemoptysis. Fever and weight loss are less commonly seen. As infection can coexist with preexisting pulmonary disease, symptoms and physical examination may be masked by the underlying pulmonary condition. Thus, it may be difficult to attribute any symptoms to the mycobacterial infection; following patients over time may be necessary to correlate the course of the infection with clinical symptoms.

Microbiological evaluation and drug susceptibility testing are essential for the accurate diagnosis and identification of NTM species and their appropriate management.^{5,16}

Sputum testing

Smear and culture of at least 3 separate expectorated morning sputum specimens are recommended. Sputum sent for culture must be decontaminated first for elimination of common bacteria and fungi. In addition, in patients with suspected tuberculosis, sputum nucleic acid amplification tests should be performed for exclusion of that diagnosis. At least 2 positive sputum cultures are needed for the diagnosis of NTM infection.

Bronchial lavage and biopsy

In case of negative sputum testing, additional testing such as bronchoscopy with bronchoalveolar lavage (BAL) or transbronchial biopsy can be performed. At least one positive BAL culture is adequate. Alternatively, lung or transbronchial biopsy with mycobacterial histopathological features and culture is diagnostic. For either sputum or BAL samples, nucleic acid probes are also commercially available that are highly accurate and can identify MAC and *M kansasii* within a day.^{17,18}

Clinical Syndromes and Imaging Findings

Cavitary type (classical)

This form typically occurs in white, middle-aged to elderly males with preexisting lung diseases such as COPD or prior granulomatous disease (including tuberculosis and sarcoidosis). It is clinically and radiologically similar in appearance to postprimary, or reactivation, tuberculosis.^{6,19,20} Patients commonly develop cough with sputum, fatigue, and weight loss, which can simulate relapse of prior tuberculosis. MAC is the frequent culprit; however, *M kansasii* and *M abscessus* can also cause similar patterns of disease.²⁰ Cough and dyspnea are common symptoms, which are difficult to distinguish from the underlying disease such as COPD. Fever and hemoptysis are less common compared with tuberculosis.²

In patients with pre-existing bronchiectasis, such as from treated tuberculosis, MAC can develop in prior areas of lung involvement. It is characterized by upper lobe cavitary lesions (Fig. 1A, B) as well as centrilobular and tree in bud nodules (Fig. 1B, C). Peribronchial consolidation, architectural distortion, and scarring can also occur, as seen in tuberculosis. Computed tomography (CT) will better characterize the cavities and

Box 1 Criteria for diagnosing NTM

Clinical and radiologic criteria

- Pulmonary symptoms AND
- Nodular or cavitary opacities on chest radiograph or bronchiectasis with multiple small nodules on CT AND
- Appropriate exclusion of other diagnoses

Microbiologic criteria

- Positive culture from at least two separate sputum samples. If results are nondiagnostic, consider repeat sputum AFB smears and cultures OR
- Positive culture result from at least one bronchial wash or lavage (regardless of AFB smear result) **OR**
- Transbronchial or other lung biopsy with mycobacterial histopathologic features (granulomatous inflammation or AFB) AND positive culture for NTM; OR
- Biopsy showing mycobacterial histopathologic features (granulomatous inflammation or AFB) AND one or more sputum or bronchial washings that are culture positive for NTM

Additional considerations

Expert consultation should be obtained when NTM recovered that are infrequently encountered or that usually represent environmental contamination.

Patients who are suspected of NTM lung disease but not meeting diagnostic criteria should be followed until diagnosis is firmly established or excluded.

Making the diagnosis of NTM lung disease does not, per se, necessitate the institution of therapy, which is a decision based on potential risks and benefits of therapy for individual patients. show associated volume loss and traction bronchiectasis. Spread of infection through bronchi is common and may involve the contralateral lung; it is characterized on CT by tree-in-bud nodules.^{6,15,20} Reportedly, NTM infections are more indolent with smaller cavities compared with TB, but this distinction is not helpful clinically.¹⁵ Lymphadenopathy and pleural effusions are relatively uncommon.^{15,20,21}

Nontuberculous Mycobacterial Infections

Nodular-bronchiectatic type (non-classic)

This is the most frequently seen type in the United States and Canada. It commonly develops in nonsmoking middle-aged to elderly white women without underlying lung disease and is sometimes referred to as the Lady Windermere syndrome.²² MAC and M kansasii are the most common culprits; however, M chelonae and M abscessus can also cause this type of infection. The clinical presentation is indolent, with many years of chronic progressive cough with or without sputum, and recurrent respiratory infections.²² Fever, dyspnea, and other constitutional symptoms such as weight loss may also occur.² This syndrome is associated with bronchiectasis, although it is not clear if bronchiectasis is the predisposing factor leading to the infection or is the result of the infection. likely both may occur.²⁰ Notably, cystic fibrosis transmembrane conductance regulator (CFTR) gene mutations are seen at increased prevalence in patients with this form of NTM, even in patients without clinically apparent cystic fibrosis, and this may be a predisposing factor to developing NTM infection.²³ Sputum cultures are less sensitive for the diagnosis as compared with the cavitary form, and thus more invasive approaches such as BAL may be required.

Chest x-ray may show atelectasis and scarring, most commonly affecting the right middle lobe and lingula (Fig. 2). CT shows bronchiolitis (centrilobular and tree in bud nodules) and bronchiectasis with predilection for the midlung zones, particularly

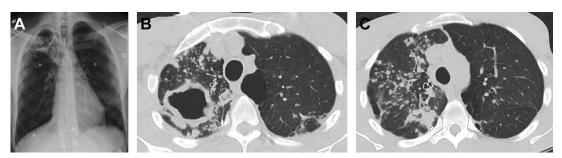

Fig. 1. 72-year-old man with *M* kansasii. (A) Chest radiograph shows cavitary consolidation in right upper lung with adjacent nodular opacities. (B) and (C), Axial chest CT shows cavity in right apical segment with adjacent centrilobular and tree in bud nodules. Note the underlying paraseptal emphysema.

Descargado para Eilyn Mora Corrales (emorac17@gmail.com) en National Library of Health and Social Security de ClinicalKey.es por Elsevier en mayo 24, 2022. Para uso personal exclusivamente. No se permiten otros usos sin autorización. Copyright ©2022. Elsevier Inc. Todos los derechos reservados.

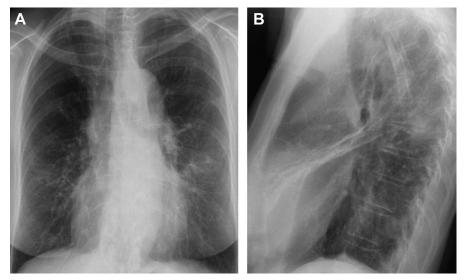

Fig. 2. 69-year-old woman with MAC. (A) Frontal and (B) lateral chest radiographs show areas of atelectasis and scarring in the right middle lobe and the lingula with bronchiectasis.

the right middle lobe and lingula (**Fig. 3**). Cavities and consolidation are uncommonly seen in this form as compared with the cavitary form of NTM^{22,24} (**Fig. 4**). Bronchiectatic airways may also contain foci of mucous plugging and are associated with air trapping (mosaic attenuation). Lymphadenopathy is rare. Atelectasis and scarring are commonly seen in the regions of bronchiectasis, again particularly in the right middle lobe and lingula.^{20,25,26} In addition, bronchiectatic NTM is associated with scoliosis and pectus excavatum.²⁷

The imaging differential diagnosis for bronchiectatic NTM includes allergic bronchopulmonary aspergillosis (ABPA), which also presents with bronchiectasis. However, ABPA does not commonly demonstrate mid-lung predominance, and is more likely to manifest an upper lobe predilection. The presence of high-attenuation mucus in dilated airways is characteristic of ABPA, though not always present. Patients will have a history of asthma or cystic fibrosis; diagnostic testing will show elevated total and aspergillus-specific IgE levels.²⁸ Other causes of bronchiectasis (eg, cystic fibrosis, ciliary dyskinesia, or chronic aspiration) tend to involve the upper or lower lung zones predominantly, rather than the mid-lung zones as with NTM.

Hypersensitivity pneumonitis

This entity, also known as hot tub lung, represents an immune reaction to inhalation of MAC, typically related to repeated exposure from hot tubs by aerosolization.²⁹ It is subacute in presentation and characterized by fever, cough, and dyspnea. Hot tub lung is similar in appearance and presentation to other forms of hypersensitivity pneumonitis, best characterized on CT by centrilobular or confluent ground glass with areas of air trapping. Patients

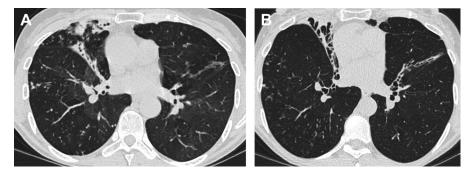

Fig. 3. 67-year-old woman with MAC. Axial CT images (*A*, *B*) show bronchiectasis in the right middle lobe and lingula with tree-in-bud nodules in the middle and lower lobes. Also, note mosaic attenuation indicative of air trapping.

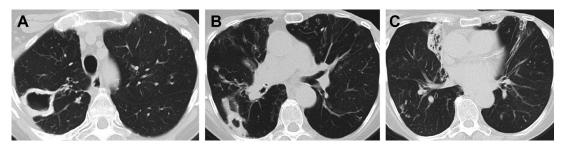

Fig. 4. 76-year-old woman with MAC, predominantly the nodular-bronchiectatic form. Axial chest CT images show midlung-predominant bronchiectasis (B, C) as well as several cavities in the right upper and lower lobes (A, B).

may develop fibrosis with long-term exposure.^{13,30} Lung biopsies will show features of hypersensitivity pneumonitis such as cellular bronchiolitis and nonnecrotizing granulomas, and cultures are often positive for MAC. The treatment is avoiding the exposure, as well as use of steroids.^{2,13,30,31}

Solitary pulmonary nodules

MAC pulmonary infection can present as solitary (or multiple) pulmonary nodules, occasionally resembling lung cancer.³² The patients are typically asymptomatic.²⁰

On CT, the nodules may display calcification and therefore be confidently diagnosed as benign. However, they are often noncalcified, causing a diagnostic dilemma (Fig. 5). Several clues may help make the correct diagnosis preoperatively. These include a tubular or branching morphology, indicating bronchiectasis with endobronchial mucus. The presence of multiple clustered nodules is also very helpful in suggesting this diagnosis. The nodules may also be cavitary (Fig. 6).^{6,20}

Disseminated in Immunocompromised Patients

Patients with HIV

NTM may cause disseminated disease in patients with HIV/AIDS. MAC is the most common agent

involved, and this entity is typically seen in patients with CD4 count less than 100 cells/mm³.²¹ Dissemination occurs by hematogenous spread from the gastrointestinal tract, which is often the initial site of infection.

Patients typically present with systemic symptoms like fever, weight loss, abdominal pain, and diarrhea. Hepatosplenomegaly and lymphadenopathy are commonly found on physical examination. Blood culture or lymph node biopsy is needed for diagnosis.

CT imaging typically shows disseminated lymphadenopathy, particularly in the mediastinum and abdomen³³ (**Fig. 7**). Disseminated infection can also involve other organs such as the liver and bone marrow leading to microabscesses and osteomyelitis.³⁴ Lung involvement may present as miliary nodules or, rarely, consolidation. Pleural effusions are uncommon.²⁰ In these severely immunocompromised patients, disseminated MAC may occur simultaneously with other opportunistic infections (eg, *Candida, Pneumocystis, Cytomegalovirus*) or Kaposi sarcoma²⁰ (**Fig. 8**).

In addition to MAC, *M xenopi* also causes disseminated disease in patients with HIV/AIDS, whereas *M kansasii* causes localized infection to the lungs, which can manifest as consolidation, often with lymphadenopathy and pleural effusions.

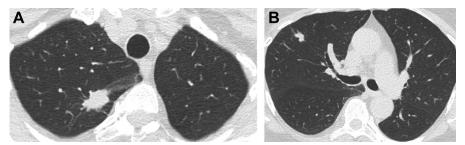

Fig. 5. 67-year-old woman with a history of breast cancer status postlumpectomy and radiotherapy presenting with chronic cough with sputum. Axial CT chest shows (*A*) right apical nodule (*B*) additional right upper lobe nodule. Subsequent FDG PET-CT showed FDG avidity in both nodules (not shown). She underwent VATS with 2 wedge resections. Pathology showed necrotizing granulomas with AFB stain suspicious for Mycobacteria. A culture of the tissue was negative and a BAL culture showed no growth. An induced sputum sample obtained was smear-positive and recovered *Mycobacterium mucogenicum*.

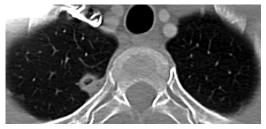

Fig. 6. 41-year-old woman with a history of colon cancer and Lynch syndrome. Axial chest CT shows a solitary cavitary nodule in the right upper lobe. Surgical resection revealed necrotizing granuloma and acidfast bacilli, presumed NTM.

Other immunocompromised patients such as those with solid organ transplants, hematologic malignancies, or those on immunosuppressive drugs (particularly TNF-alpha inhibitors) can also develop disseminated NTM, usually with MAC and *M kansasii*, but this occurs much less commonly than in patients with HIV/AIDS.^{20,33} As discussed earlier, NTM may be isolated from blood cultures in disseminated disease. Clinical and radiological manifestations are similar to those seen in patients with HIV. Localized abscess may also be seen throughout the body in disseminated infection²⁰ (Fig. 9).

The differential diagnosis of disseminated NTM in immunocompromised patients includes other disseminated infections (TB, bacterial, and fungal), although mycobacteria are more commonly associated with necrotic lymphadenopathy than other agents. Disseminated malignancy, including Kaposi sarcoma and lymphoma, may also lead to diffuse lymphadenopathy.

Immune reconstitution inflammatory syndrome Immune reconstitution inflammatory syndrome (IRIS) may develop in patients with HIV and MAC infection after beginning antiretroviral therapy. IRIS represents a response of the now healthier immune system to a pre-existing infection. IRIS has been associated with a variety of preexisting pathogens, such as tuberculosis, MAC, cryptococcus, cytomegalovirus, and Pneumocystis jirovecii. Fever, shortness of breath, night sweats, and weight loss are common symptoms and mimic worsening of the infection itself.³⁵ Patients with AIDS with low pretreatment CD4 count (<100 cells/ μ L) are at particular risk.^{36,37} The diagnosis is made on clinical grounds and based on positive virological and immunologic response to antiretroviral therapy,³⁸ although occasionally repeat biopsy may be pursued. The treatment for IRIS is to continue both antiretroviral and antimicrobial therapies. Steroids may be needed in those patients who develop severe symptoms.39

Radiological findings mimic worsening of the infection in the setting of improving immunologic function. The most common finding consists of intrathoracic lymphadenopathy, which may be necrotic. Consolidation and tree in bud nodules, as well as pleural and pericardial effusions, may also occur though less commonly.²⁰

MonoMAC syndrome

Monocytopenia and mycobacterial infection (MonoMAC syndrome) is a clinical phenotype of germline GATA2 mutations, resulting in loss of function of a gene controlling many aspects of hematopoiesis and lymphatic formation.40 Patients present with peripheral cytopenias and are at risk of transformation to acute leukemia. Bone marrow biopsy will show a hypocellular bone marrow; the diagnosis is then made via gene sequencing.⁴⁰ Severe and recurrent NTM infections, as well as opportunistic fungal (most commonly Histoplasma) and disseminated human papillomavirus infections, are commonly seen.40,41 Imaging patterns are similar to other disseminated NTM infections including lymphadenopathy and nodular opacities in the lungs (Fig. 10).

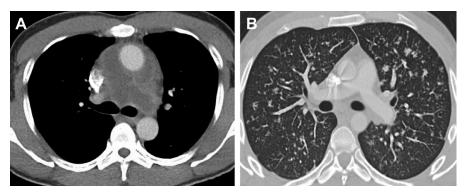

Fig. 7. 43-year-old man with HIV/AIDS. Axial CT images show (A) extensive necrotic mediastinal lymphadenopathy and (B) diffusely scattered nodules in both lungs.

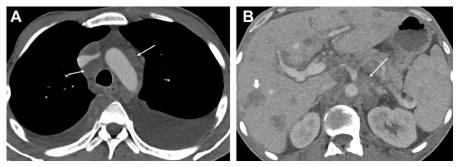

Fig. 8. 37-year-old man with AIDS and CD4 count of $14/\mu$ L, diagnosed with cutaneous and lymph node Kaposi sarcoma as well as disseminated MAC infection. CT images show (*A*) mediastinal and abdominal lymphadenopathy (*white arrows*), biopsy-proven MAC, as well as (*B*) multiple hepatic lesions, likely Kaposi sarcoma (*broad white arrow*).

Patients with Esophageal Dysmotility

Rapidly growing mycobacterial species such as *M* fortuitum and *M* chelonae have been isolated in infections in patients with esophageal dysfunction, such as from achalasia, hiatal hernia, stroke, and prior esophagectomy. Chronic aspiration is most likely the mechanism of infection and may be complicated by lipoid pneumonia.^{20,42} Chest radiograph and CT show unilateral or bilateral patchy nodular or consolidative opacities resembling aspiration.⁶ Lung abscesses due to recurrent aspiration have also been described.^{43,44} Treatment of esophageal disorders is important for prevention and recovery in these patients.⁴²

Management

The need for and goals of treatment for NTM depend on multiple factors, including the clinical syndrome and patient immune status. Here we will briefly review considerations for the most common agent, MAC. Note that patients must first meet the clinical, radiographic, and microbiologic criteria for NTM infection (see **Box 1**).

The mainstay of therapy for MAI is prolonged, multiagent therapy as detailed below. Because these agents are sometimes difficult to tolerate, a risk-benefit analysis must be considered for each patient. For patients with noncavitary nodular bronchiectatic disease, close observation with serial sputum cultures and CT imaging is an initial option. More than half of patients with nodular bronchiectatic disease eventually progress with time and require treatment; however, some untreated patients may clear MAC from their sputum spontaneously.⁴⁵

For patients with cavitary disease or positive sputum culture, treatment should be considered.46,47 The goal of therapy is achieving 12 months of negative culture¹⁶ and imaging stability. In patients with macrolide-sensitive noncavitary MAC infection, at least 3-drug combination therapy is advised, usually a combination of a macrolide (azithromycin or clarithromycin), rifampin, and ethambutol.^{16,48} For patients with severe (cavitary) and life-threatening infections, a parenteral aminoglycoside such as amikacin should be used for an initial 8 to 12 weeks of therapy or even longer. For those who have mild disease and cannot tolerate 3 drugs, a 2-drug regimen (azithromycin or clarithromycin and ethambutol) can be considered.49

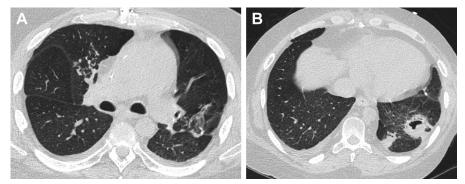

Fig. 9. 57-year-old man status postcardiac transplant, with *M kansasii* infection. Axial chest CT images show treein-bud nodules in the right upper lobe and a left lower lobe cavity, representing a lung abscess.

405

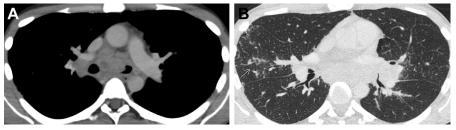

Fig. 10. 33-year-old man with MonoMAC syndrome (GATA2 mutation). (*A*) CT shows extensive mediastinal and hilar lymphadenopathy and (*B*) tree-in-bud nodules in the right middle lobe (*arrow*).

In patients with macrolide-resistant infection, ethambutol is still used as an immunomodulator, and a combination of rifamycin or rifabutin, ethambutol, clofazimine, and a parenteral aminoglycoside are used. For *M kansasii* infection, the preferred regiment is combination therapy with isoniazid, rifampin, and ethambutol.^{5,50}

Surgical resection by lobectomy for localized disease or pneumonectomy for extensive cavitary disease is considered in some patients who fail medical therapy.^{44,51,52} One study showed that only 16% of patients were culture-positive after surgery compared with 44% before surgery.⁵³

SUMMARY

NTM infections are on the rise worldwide, particularly in the Western world. They cause a wide range of pulmonary and systemic manifestations described by various clinical and radiological types. The two most common types are as follows: classical cavitary type, seen with preexisting lung disease, and the nonclassical bronchiectatic type, seen in elderly women without preexisting lung disease. Disseminated infections by the hematogenous route are common in immunocompromised patients including those with HIV.

CLINICS CARE POINTS

- Bronchiectatic NTM presents with bronchiectasis and tree-in-bud nodules in the midlung zones.
- Cavitary NTM disease is most common in elderly males with pre-existing lung disease and simulates tuberculosis.
- Disseminated NTM infections occur in severely immunocompromised patients, particularly those with HIV/AIDS.

DISCLOSURE

The authors have nothing to disclose.

REFERENCES

- Stout JE. Evaluation and management of patients with pulmonary nontuberculous mycobacterial infections. Expert Rev Anti Infect Ther 2006;4(6):981–93.
- Weiss CH, Glassroth J. Pulmonary disease caused by nontuberculous mycobacteria. Expert Rev Respir Med 2012;6(6):597–612.
- Jones D, Havlir DV. Nontuberculous mycobacteria in the HIV infected patient. Clin Chest Med 2002;23(3): 665–74.
- Wassilew N, Hoffmann H, Andrejak C, et al. Pulmonary disease caused by non-tuberculous mycobacteria. Respiration 2016;91(5):386–402.
- Griffith DE, Aksamit T, Brown-Elliott BA, et al. An official ATS/IDSA statement: diagnosis, treatment, and prevention of nontuberculous mycobacterial diseases. Am J Respir Crit Care Med 2007;175(4):367–416.
- Miller WT Jr. Spectrum of pulmonary nontuberculous mycobacterial infection. Radiology 1994;191(2): 343–50.
- Chapman JS. The atypical mycobacteria. Am Rev Respir Dis 1982;125(3 Pt 2):119–24.
- Goslee S, Wolinsky E. Water as a source of potentially pathogenic mycobacteria. Am Rev Respir Dis 1976;113(3):287–92.
- Gruft H, Falkinham JO 3rd, Parker BC. Recent experience in the epidemiology of disease caused by atypical mycobacteria. Rev Infect Dis 1981;3(5):990–6.
- Aitken ML, Limaye A, Pottinge P, et al. Respiratory outbreak of Mycobacterium abscessus subspecies massiliense in a lung transplant and cystic fibrosis center. Am J Respir Crit Care Med 2012;185:231–2.
- O'Brien RJ. The epidemiology of nontuberculous mycobacterial disease. Clin Chest Med 1989;10(3): 407–18.
- Falkinham JO 3rd. Environmental sources of nontuberculous mycobacteria. Clin Chest Med 2015; 36(1):35–41.
- Marras TK, Wallace RJ Jr, Koth LL, et al. Hypersensitivity pneumonitis reaction to Mycobacterium

Nontuberculous Mycobacterial Infections

avium in household water. Chest 2005;127(2): 664-71.

- Prevots DR, Shaw PA, Strickland D, et al. Nontuberculous mycobacterial lung disease prevalence at four integrated health care delivery systems. Am J Respir Crit Care Med 2010;182(7):970–6.
- Erasmus JJ, McAdams HP, Farrell MA, et al. Pulmonary nontuberculous mycobacterial infection: radiologic manifestations. Radiographics 1999;19(6): 1487–505.
- Daley CL, laccarino JM, Lange C, et al. Treatment of nontuberculous mycobacterial pulmonary disease: an official ATS/ERS/ESCMID/IDSA clinical practice guideline. Clin Infect Dis 2020;71(4):e1–36.
- Goto M, Okuzumi K, Oka S, et al. Identification of mycobacteria by the acridinium-ester labeled DNA probes for M. tuberculosis and M. aviumintracellulare complex in culture and its clinical application. Kansenshogaku Zasshi 1992;66(1):81–6.
- Body BA, Warren NG, Spicer A, et al. Use of Gen-Probe and Bactec for rapid isolation and identification of mycobacteria. Correlation of probe results with growth index. Am J Clin Pathol 1990;93(3): 415–20.
- Ahn CH, McLarty JW, Ahn SS, et al. Diagnostic criteria for pulmonary disease caused by Mycobacterium kansasii and Mycobacterium intracellulare. Am Rev Respir Dis 1982;125(4):388–91.
- Martinez S, McAdams HP, Batchu CS. The many faces of pulmonary nontuberculous mycobacterial infection. AJR Am J Roentgenol 2007;189(1): 177–86.
- Kilby JM, Gilligan PH, Yankaskas JR, et al. Nontuberculous mycobacteria in adult patients with cystic fibrosis. Chest 1992;102(1):70–5.
- Reich JM, Johnson RE. Mycobacterium avium complex pulmonary disease. Incidence, presentation, and response to therapy in a community setting. Am Rev Respir Dis 1991;143(6):1381–5.
- Jang MA, Kim SY, Jeong BH, et al. Association of CFTR gene variants with nontuberculous mycobacterial lung disease in a Korean population with a low prevalence of cystic fibrosis. J Hum Genet 2013;58(5):298–303.
- Koh WJ, Lee KS, Kwon OJ, et al. Bilateral bronchiectasis and bronchiolitis at thin-section CT: diagnostic implications in nontuberculous mycobacterial pulmonary infection. Radiology 2005;235(1):282–8.
- Wittram C, Weisbrod GL. Mycobacterium avium complex lung disease in immunocompetent patients: radiography-CT correlation. Br J Radiol 2002;75(892):340–4.
- Hollings NP, Wells AU, Wilson R, et al. Comparative appearances of non-tuberculous mycobacteria species: a CT study. Eur Radiol 2002;12(9):2211–7.
- 27. Kartalija M, Ovrutsky AR, Bryan CL, et al. Patients with nontuberculous mycobacterial lung disease

exhibit unique body and immune phenotypes. Am J Respir Crit Care Med 2013;187(2):197-205.

- Jeong YJ, Kim KI, Seo IJ, et al. Eosinophilic lung diseases: a clinical, radiologic, and pathologic overview. Radiographics 2007;27(3):617–37 [discussion: 637-9].
- Cappelluti E, Fraire AE, Schaefer OP. A case of "hot tub lung" due to Mycobacterium avium complex in an immunocompetent host. Arch Intern Med 2003; 163(7):845–8.
- Pham RV, Vydareny KH, Gal AA. High-resolution computed tomography appearance of pulmonary Mycobacterium avium complex infection after exposure to hot tub: case of hot-tub lung. J Thorac Imaging 2003;18(1):48–52.
- Embil J, Warren P, Yakrus M, et al. Pulmonary illness associated with exposure to Mycobacterium-avium complex in hot tub water. Hypersensitivity pneumonitis or infection? Chest 1997;111(3):813–6.
- Lim J, Lyu J, Choi CM, et al. Non-tuberculous mycobacterial diseases presenting as solitary pulmonary nodules. Int J Tuberc Lung Dis 2010;14(12):1635–40.
- Aronchick JM, Miller WT Jr. Disseminated nontuberculous mycobacterial infections in immunosuppressed patients. Semin Roentgenol 1993;28(2): 150–7.
- Nalaboff KM, Rozenshtein A, Kaplan HM. Imaging of mycobacterium avium-intracellulare infection in AIDS patients on highly active antiretroviral therapy: reversal syndrome. AJR Am J Roentgenol 2000;175(2):387–90. https://doi.org/10.2214/ajr.175.2.1750387.
- Goebel FD. Immune reconstitution inflammatory syndrome (IRIS)–another new disease entity following treatment initiation of HIV infection. Infection 2005; 33(1):43–5.
- Ratnam I, Chiu C, Kandala NB, et al. Incidence and risk factors for immune reconstitution inflammatory syndrome in an ethnically diverse HIV type 1-infected cohort. Clin Infect Dis 2006;42(3):418–27. https://doi.org/10.1086/499356.
- Manabe YC, Campbell JD, Sydnor E, et al. Immune reconstitution inflammatory syndrome: risk factors and treatment implications. J Acquir Immune Defic Syndr 2007;46(4):456–62.
- Breton G, Duval X, Estellat C, et al. Determinants of immune reconstitution inflammatory syndrome in HIV type 1-infected patients with tuberculosis after initiation of antiretroviral therapy. Clin Infect Dis 2004;39(11):1709–12.
- Meintjes G, Stek C, Blumenthal L, et al. Prednisone for the prevention of paradoxical tuberculosisassociated IRIS. N Engl J Med 2018;379(20): 1915–25.
- 40. Camargo JF, Lobo SA, Hsu AP, et al. MonoMAC syndrome in a patient with a GATA2 mutation: case report and review of the literature. Clin Infect Dis 2013;57(5):697–9.

- 41. Vinh DC, Patel SY, Uzel G, et al. Autosomal dominant and sporadic monocytopenia with susceptibility to mycobacteria, fungi, papillomaviruses, and myelodysplasia. Blood 2010;115(8):1519–29.
- Hadjiliadis D, Adlakha A, Prakash UB. Rapidly growing mycobacterial lung infection in association with esophageal disorders. Mayo Clin Proc 1999; 74(1):45–51.
- Banerjee R, Hall R, Hughes GR. Pulmonary Mycobacterium fortuitum infection in association with achalasia of the oesophagus. Case report and review of the literature. Br J Dis Chest 1970;64(2): 112–8.
- Shiraishi Y, Nakajima Y, Katsuragi N, et al. Pneumonectomy for nontuberculous mycobacterial infections. Ann Thorac Surg 2004;78(2):399–403.
- Kwon BS, Lee JH, Koh Y, et al. The natural history of non-cavitary nodular bronchiectatic Mycobacterium avium complex lung disease. Respir Med 2019; 150:45–50.
- **46.** Pan SW, Shu CC, Feng JY, et al. Microbiological persistence in patients with mycobacterium avium complex lung disease: the predictors and the impact on radiographic progression. Clin Infect Dis 2017;65(6):927–34.
- Hwang JA, Kim S, Jo KW, et al. Natural history of Mycobacterium avium complex lung disease in

untreated patients with stable course. Eur Respir J 2017;49(3):1600537.

- van Ingen J. Diagnosis of nontuberculous mycobacterial infections. Semin Respir Crit Care Med 2013; 34(1):103–9.
- Haworth CS, Banks J, Capstick T, et al. British Thoracic Society guidelines for the management of non-tuberculous mycobacterial pulmonary disease (NTM-PD). Thorax 2017;72(Suppl 2):ii1–64.
- Nachiappan AC, Rahbar K, Shi X, et al. Pulmonary Tuberculosis: Role of Radiology in Diagnosis and Management. Radiographics 2017;37(1):52–72.
- Shiraishi Y, Fukushima K, Komatsu H, et al. Early pulmonary resection for localized Mycobacterium avium complex disease. Ann Thorac Surg 1998; 66(1):183–6.
- Nelson KG, Griffith DE, Brown BA, et al. Results of operation in Mycobacterium avium-intracellulare lung disease. Ann Thorac Surg 1998;66(2):325–30.
- 53. Yu JA, Pomerantz M, Bishop A, et al. Lady Windermere revisited: treatment with thoracoscopic lobectomy/segmentectomy for right middle lobe and lingular bronchiectasis associated with nontuberculous mycobacterial disease. Eur J Cardiothorac Surg 2011;40(3):671–5.